Quality Control Tutorial for DTI



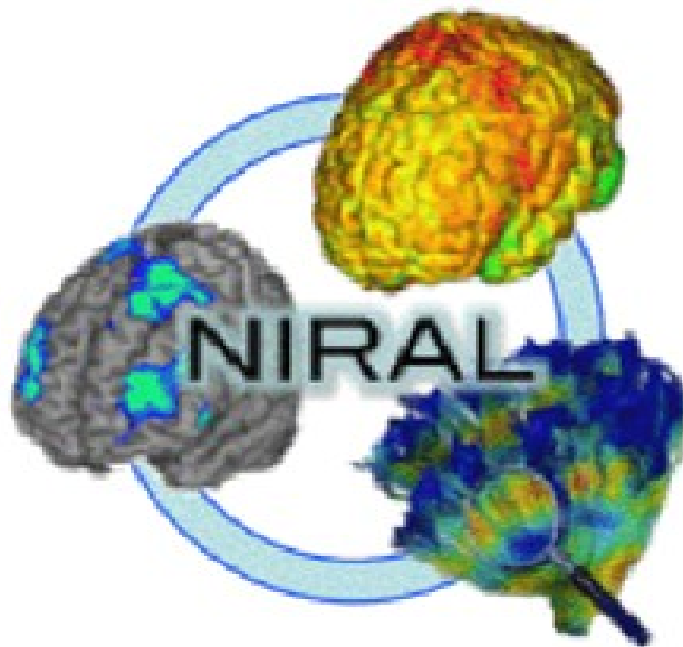

UNC Neuro Image and Research Analysis Laboratories
Cheryl Dietrich, Joseph Blocher, Martin Styner

There are three main steps to Quality Control protocol for DTI

- 1.) DICOM conversion – Download and conversion of files to .nrrd files for use in programs
- 2.) DTIPrep Automatic QC – Execution of a protocol script to automatically QC scans
- 3.) Visual DWI & DTI QC – Visual recheck of DTIPrep QC results, preliminary fiber tracking, and visual check of signal loss and anomalies

I. DICOM conversion

A. Conversion of Dicom to NHDR

Step	Description	Action
1	Go to subject folder	<i>example</i> <code>cd /projects4/CHDI_TrackHD/HDNI/<subjectID></code>
2a	Run Dicom conversion	DicomToNrrdConverter -- inputDicomDirectory <path to directory with dcms> -- outputVolume <subjectID_dwi.nrrd> - outputDirectory <path to output directory>
2b	Optional: add option to the command to write a report for debugging	DicomToNrrdConverter -- inputDicomDirectory <path to directory with dcms> -- outputVolume <subjectID_dwi.nrrd> - outputDirectory <path to output directory> -- writeProtocolGradientsFile >! <DicomConvReport.txt>
3	Verify correct conversion with DTIPrep	DTIPrep – In DTIPrep GUI, click on “File” and then “Open DWI” to open the .nrrd file
4	Record conversion date in notes	

II. DTIPrep Automatic QC

A. Initial Visual QC

- i. In DTIPrep, review baseline images in axial, sagittal, and coronal views. Note any issues of coverage, i.e. inferior axial slices missing such as the cerebellum and temporal lobe, and/or superior slices missing. Second, for future reference, notice any artifacts or motion in these scans, i.e. “venetian blind” effect, checkers, etc. DTIPrep will automatically detect and extract most of these artifacts. For more details on these artifacts see section III - “Visual DWI & DTI QC”

Figure 1.1 Some basic functions in DTIPrep GUI – See Table 1 in Appendix for more information



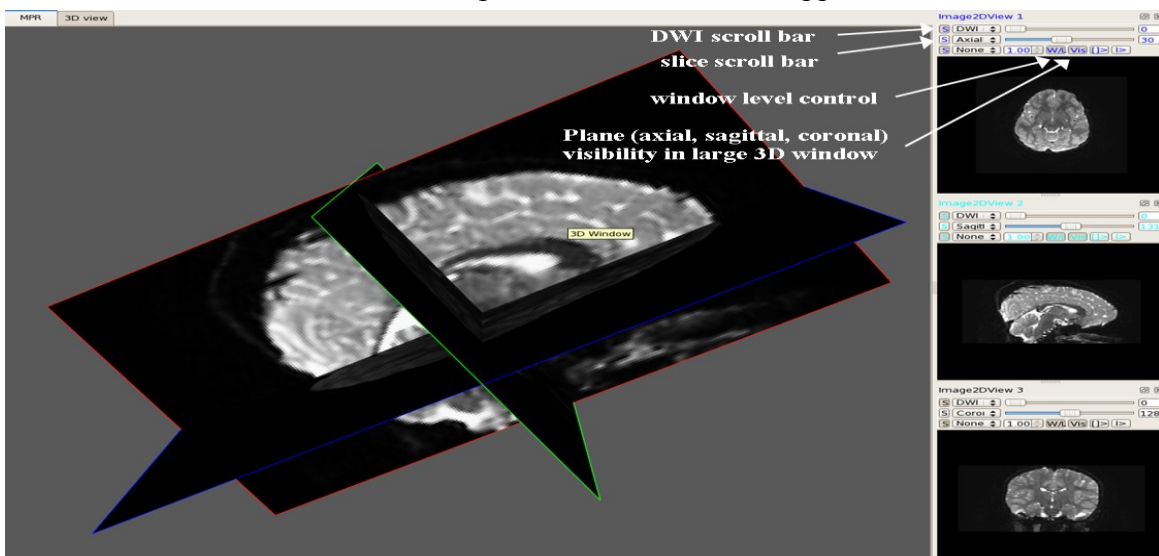

Note: In the TrackHD study, coverage issues automatically received a rating of “Borderline” with rankings of minor, intermediate, and severe appearing in the notes. Depending on the type of analysis, full coverage may be required to produce a suitable atlas.

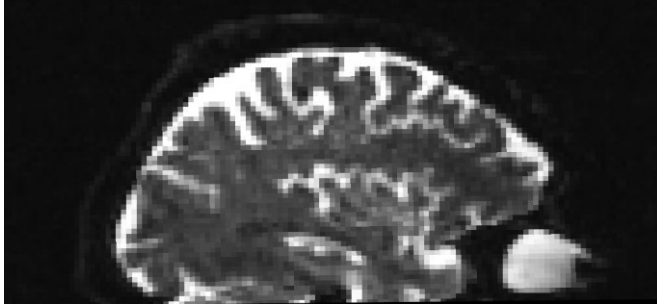

Figure 1.2

“Bad coverage (severe)” a scan missing nearly all of the cerebellum and a large portion of the temporal lobe

Figure 1.3 Good coverage



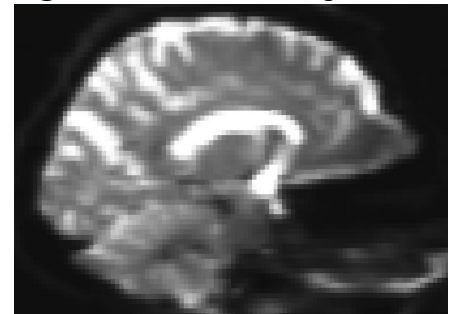

B. Run Protocol

- i. Click on the “Protocol” tab on the left side of the screen. Select “Load” and choose the appropriate protocol file. (If no protocol file exists, one may be created using the “Default option” – parameters should be adjusted according to the data)
- ii. Optional – Enable specific denoising filter plugins from Slicer for smoothing. Denoising filters may be used if low signal-to-noise (SNR) is a potential problem in the data. The first filter is the RicianLMMSE¹ (DENOISING_bCheck) and is applied to individual DWIs before automatic QC checks and EddyCurrent motion correction. The second filter is the JointRicianLMMSE² (JOINTDENOISING_bCheck) and is applied jointly after automatic QC steps are complete. The Joint Rician smoothes more aggressively than the Rician filter. It is optimal to apply only one filter at a time. The parameter settings in DTIPrep1.1.6 are the default parameter settings in Slicer and may be adjusted in the protocol tab.
- iii. Optional – Disable “DTI_bCompute” option in the default protocol by clicking on the value “Yes,” changing it to “No” and saving the protocol. This will prevent extra files (scalar diffusion, colorFA, etc.) from being created if further visual checking is planned after automatic QC. See Figure 1.6
- iv. Click on RunByProtocol button on the bottom of the DTIPrep box. The RunProtocol progress bar at the bottom of the screen will stop when the protocol is finished.
- v. Optional – To see the specific results of automatic QC, click on the QCResults tab, then select the “Load” button next to the created _XMLQCResult.xml file. When the pop-up box asks “Do you want to do visual checking?” select “No.” Results are also displayed on the command line. See Figure 1.7

Figure 1.4 Loading and running QC protocol files in DTIPrep GUI

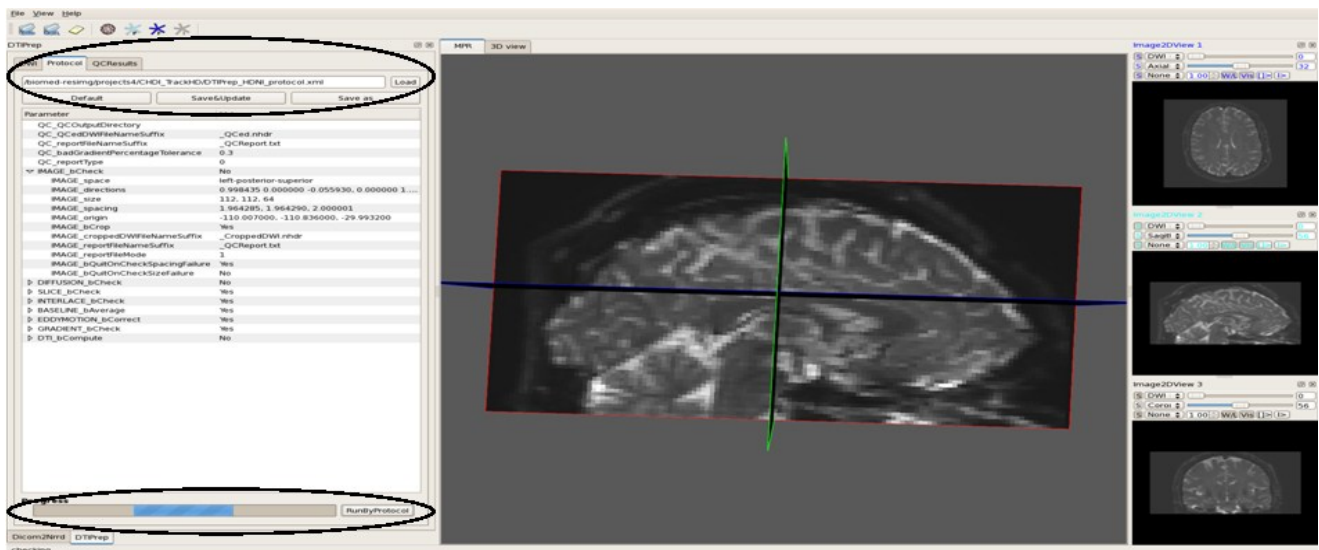

Figure 1.5 and 1.6 – Plug-in features available in DTIPrep1.1.6 protocol



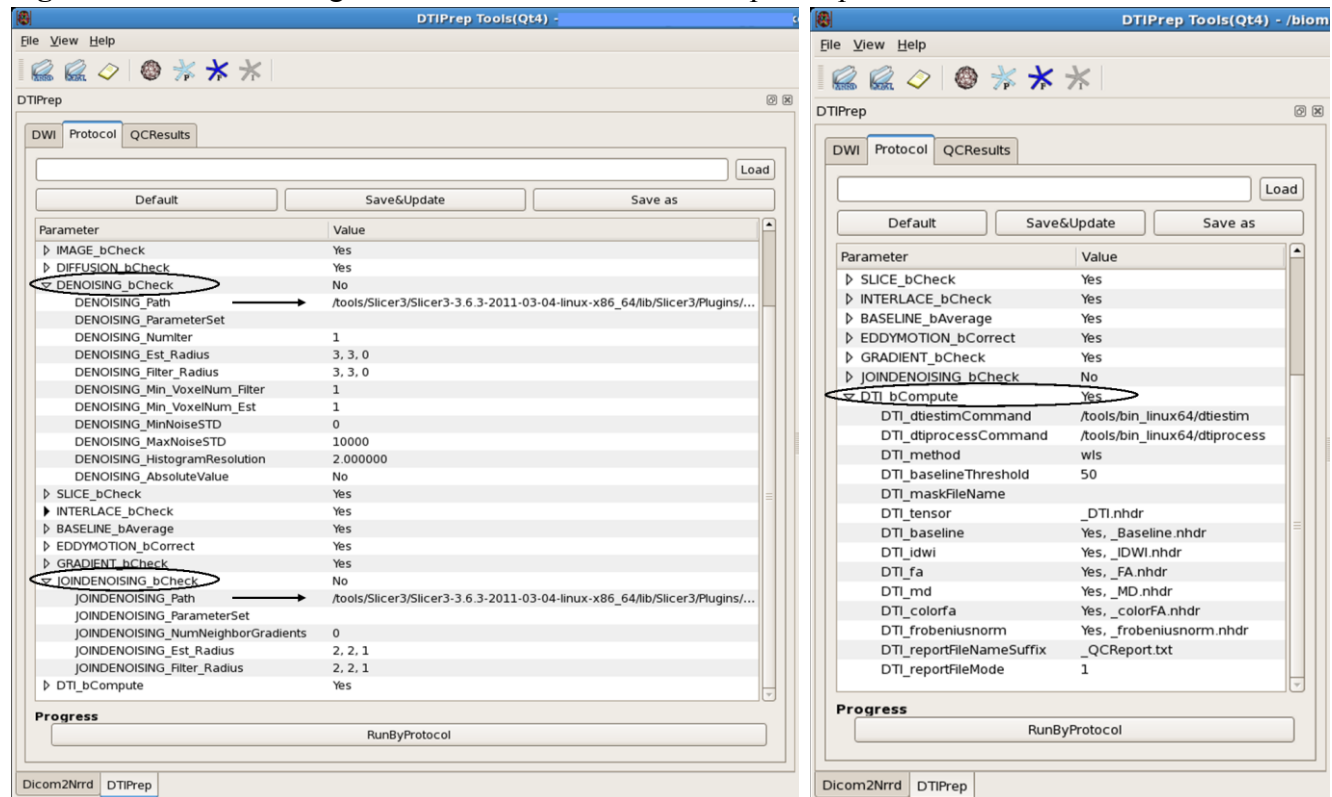

Both figures show DTIPrep GUI displaying the protocol tab. On the left, Figure 1.5 highlights two denoising filters included in the default protocol parameters. The arrows in the figure point to the input paths for these tools. Note that Slicer must be installed and the paths must be correct in order to use these functions. In Figure 1.6 on the right, a DTI file conversion option is highlighted. This function also requires proper installation and paths to external tools.

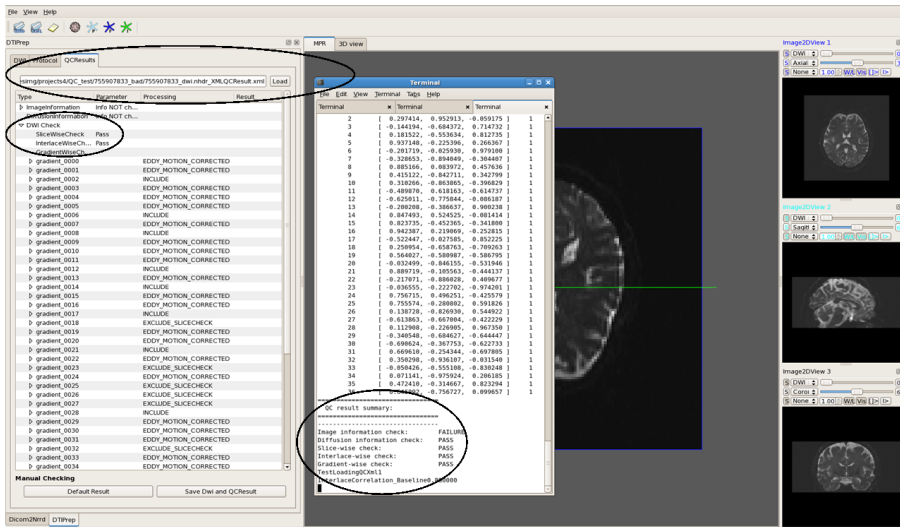

Figure 1.7
Command line showing results overlaying DTIPrep GUI with protocol results under the QCResults tab

III. Visual DWI & DTI QC

A. Visual DWI QC

- i. After the protocol runs, open the new QCed `~_dwi_QCed.nrrd` file. On the QCResults tab, load the `~XMLQCRresult.xml` file created by DTIPrep
- ii. When prompted “Do you want to do Visual Checking?” Click “Yes”
- iii. Selecting a representative slice, examine axial, sagittal and coronal views across all DWI gradients; adjust contrast and scroll through other slices as necessary.
- iv. Document any perceived image quality issues; i.e. “venetian blind” effect/horizontal stripes (Fig. 2.2), “checkers” effects - particularly in axial views (Fig. 2.3), motion artifacts, geometric artifacts, “bar” artifacts, distortion, “Z-stripe” artifacts, gradients with intensity differences between slices (Fig. 2.6), “cartoon/blur” artifacts (Figs. 2.12-13) and any other anomalies.
- v. For each direction deemed appropriate for manual exclusion based on image quality, go to the QCResults tab, follow the drop-down menus:
Dwi Check>gradient #>Visual Check then double-click on “VC_status” and select “Exclude” in the pop-up box.
 - a) General, mild, distortions often seen in the pre-frontal lobe are not usually excluded
 - b) Certain artifacts may occur across most or all gradients. In these cases, perform further analysis and documentation of the artifact. If the artifact is associated with a particular scan, that scan may receive a “Fail” rating.
 - c) If the artifact is present in multiple scans from the same protocol a determination of a “Borderline” rating might be made in the interest of preserving data. [In this study, Zoltan-protocol-related distortion was associated with gradient-consistent artifacts (see Figures 2.7-2.10)] Following this conclusion, carefully record the nature and location of the artifact and include this information.
- vi. Record the amount and gradient numbers of manually excluded directions in notes. Select the “Save Dwi and QCResult” button under “Manual Checking” to save the changes in the `~QCResult.xml` file and create a new `~VC.nrrd` file [The `~QCResult.xml` file shows an Original_Index next to a number. This number represents the original gradient number in the `~_dwi.nrrd` file. During automatic QC, the gradients are renumbered after exclusions. For example, the 21st DWI in the QC file may be the 26th DWI in the original.]

Figure 2.1 Visual Checking/Manual Exclusion of “bad” gradients.



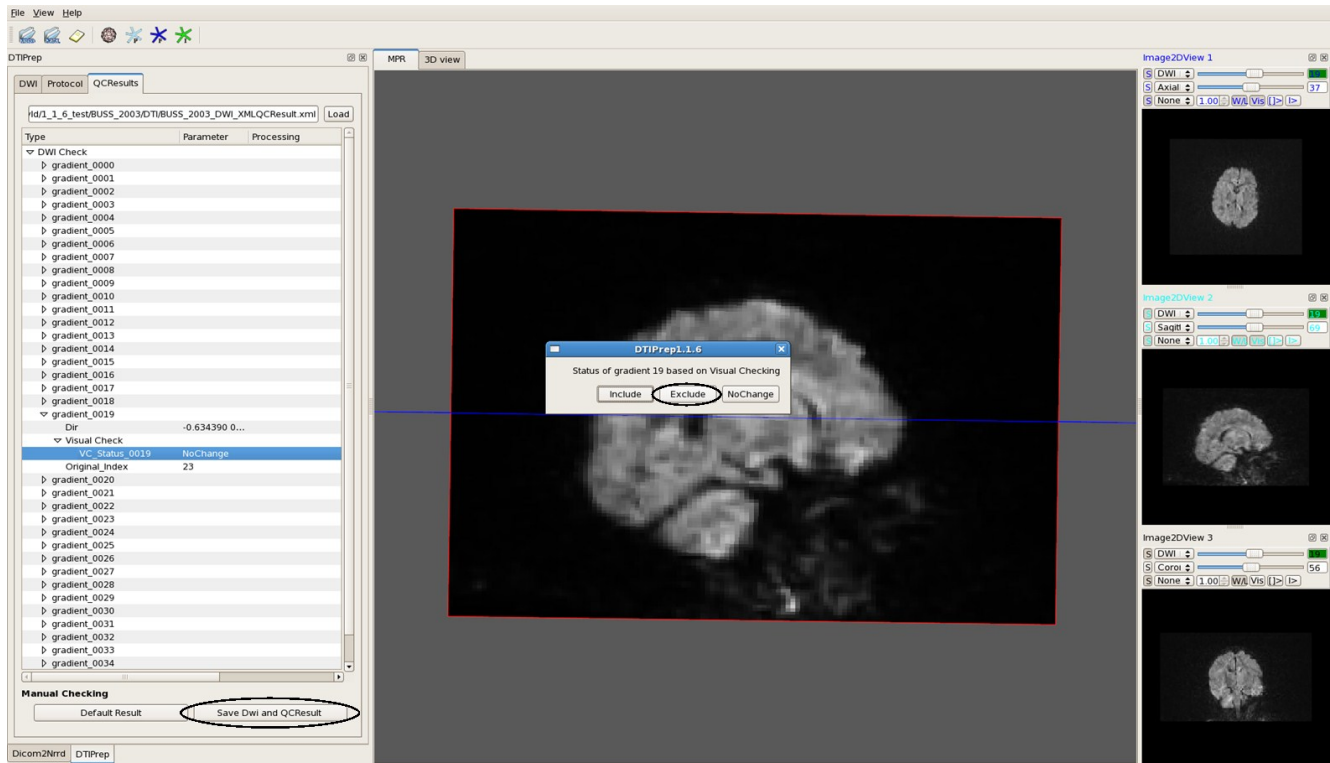

Examples of visual artifacts found in DWI images are on the following pages: 6-10

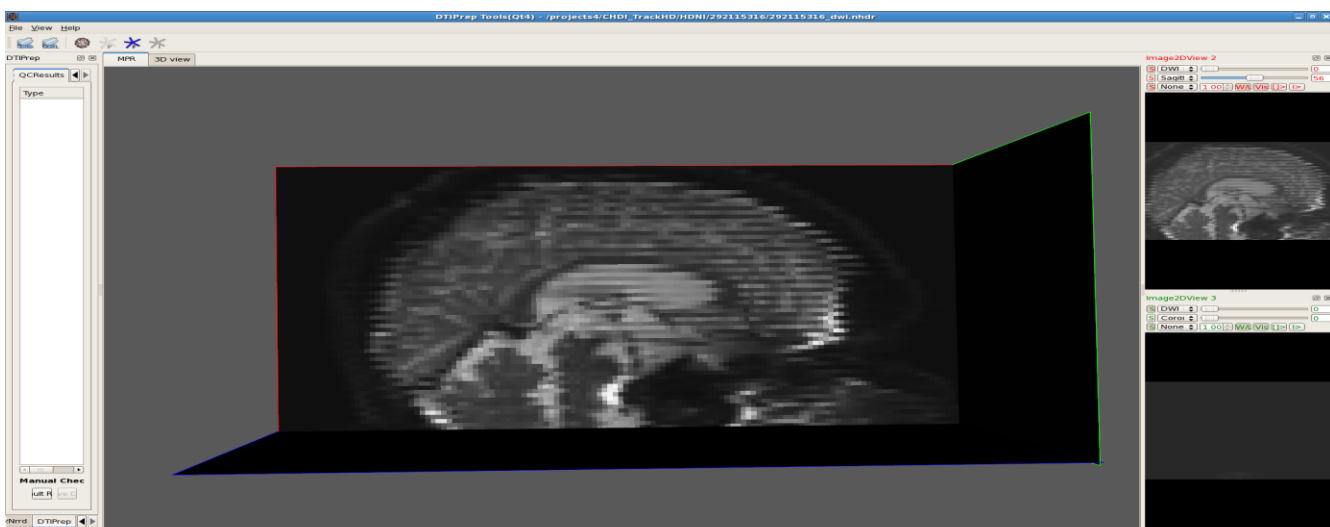

Figure 2.2 “Venetian Blind” Effect A clear example of the “venetian blind” artifact as seen in DTIPrep

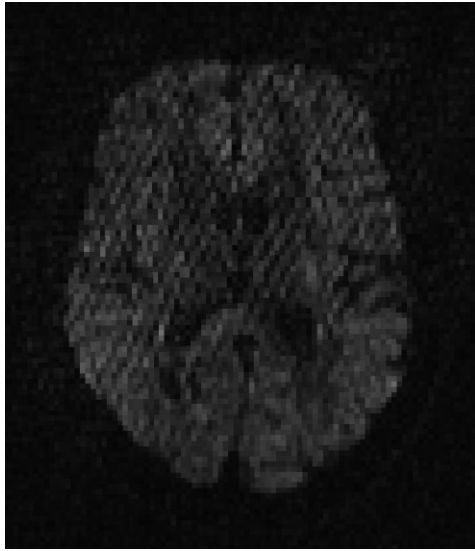

Figure 2.3 (left) “Checkers” artifact shown in an axial slice in a DWI gradient

This artifact occurs most commonly in scans that also have a three-stripe blurring effect. In this study, some of the Siemens’ protocol dataset contained these three-stripe blur artifacts as shown below in Fig. 1.6

Figure 2.4 (right) “Three-stripe blur” artifact in sagittal view of DWI gradients

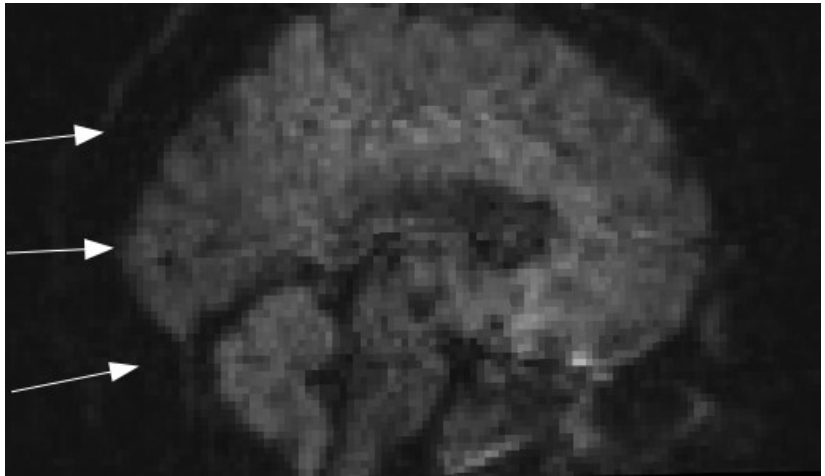

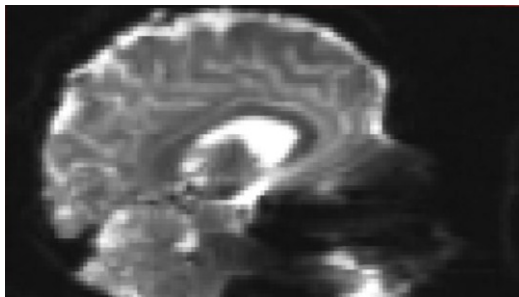

Figure 2.5 (left) Frontal Distortions
Distortion clearly visible in a baseline image from a Zoltan-protocol dataset

Figure 2.6 DWI with a high-intensity axial slice as displayed in DTIPrep

Although in the sagittal view this slice appears only halfway bright, both the axial and coronal views show a consistent difference in intensity compared to the surrounding slices; this gradient was excluded



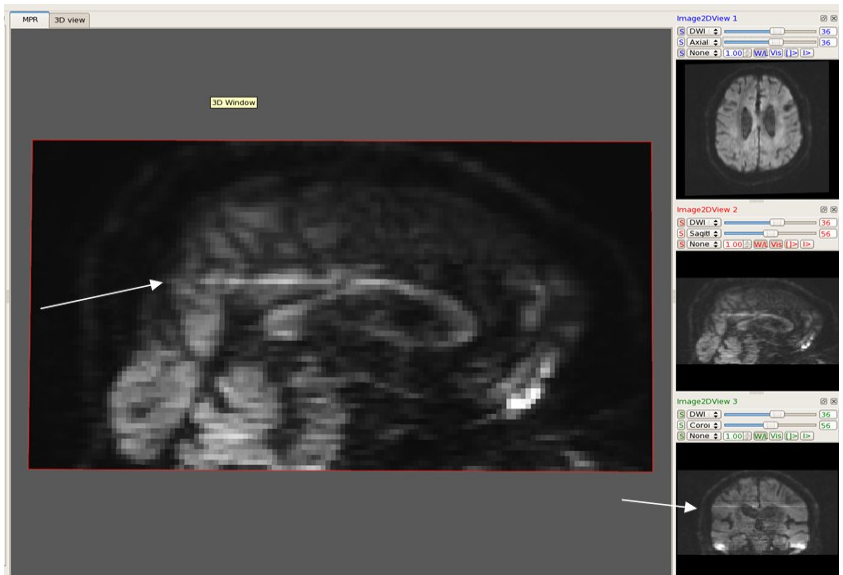

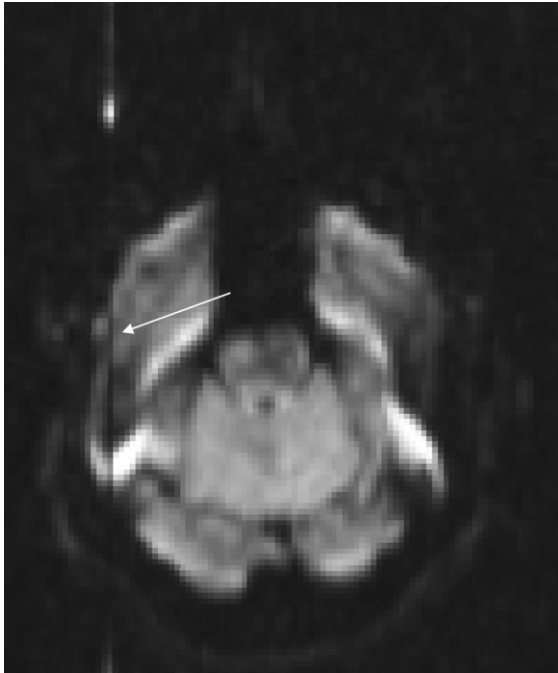

Figure 2.7 Distortion-related artifact “Z stripe” running in the anterior/posterior direction and visible in axial slices and occasionally in sagittal view. Prominent in Zoltan protocol.

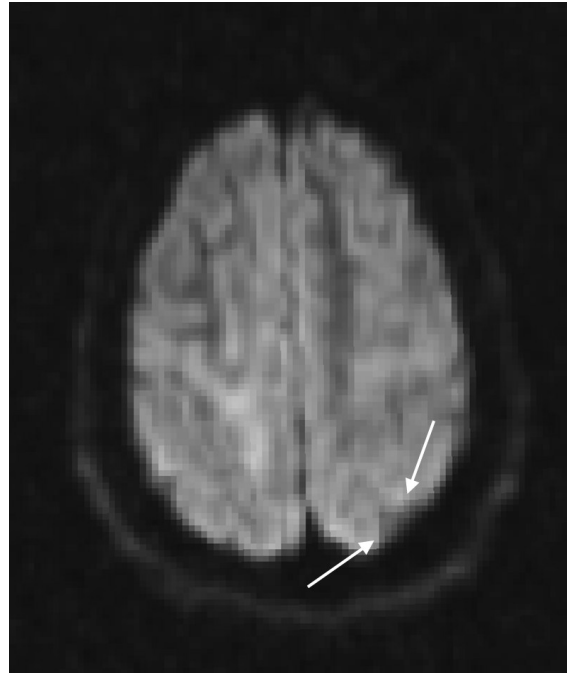

Figure 2.8 One type of geometric artifact, triangular in shape, possibly caused by eddy current motion

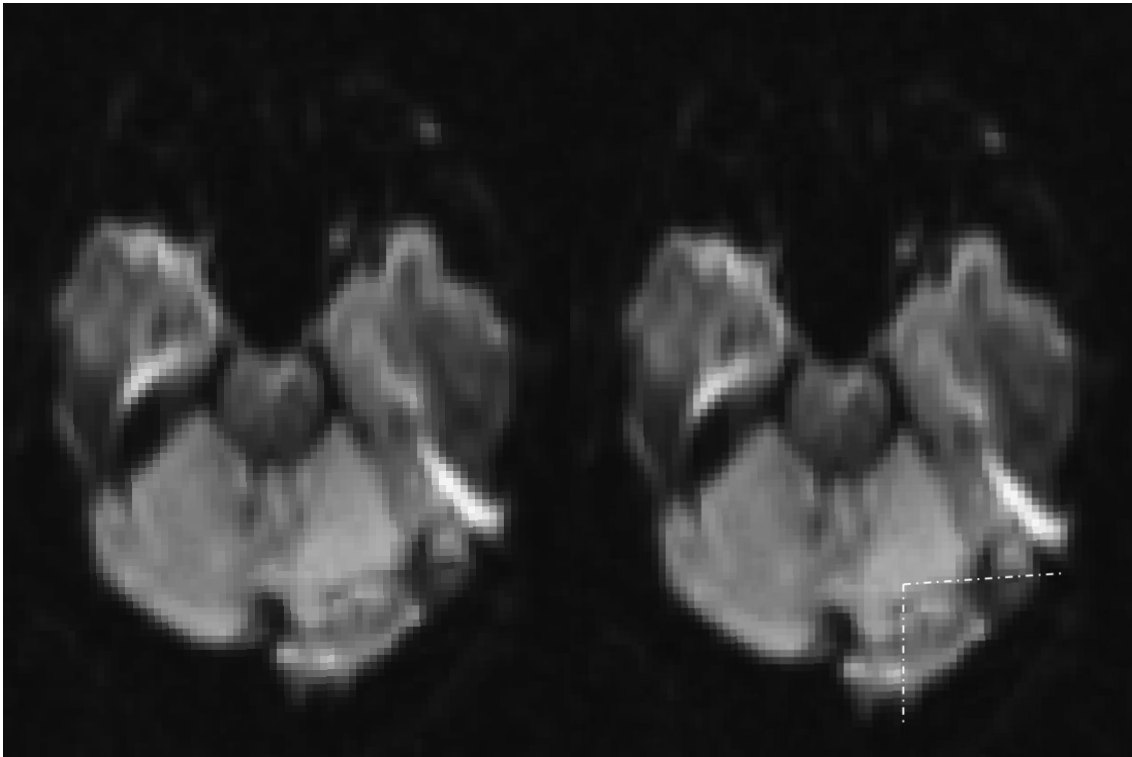

Figure 2.9 Another type of triangle-shaped geometric artifact, outlined on the right

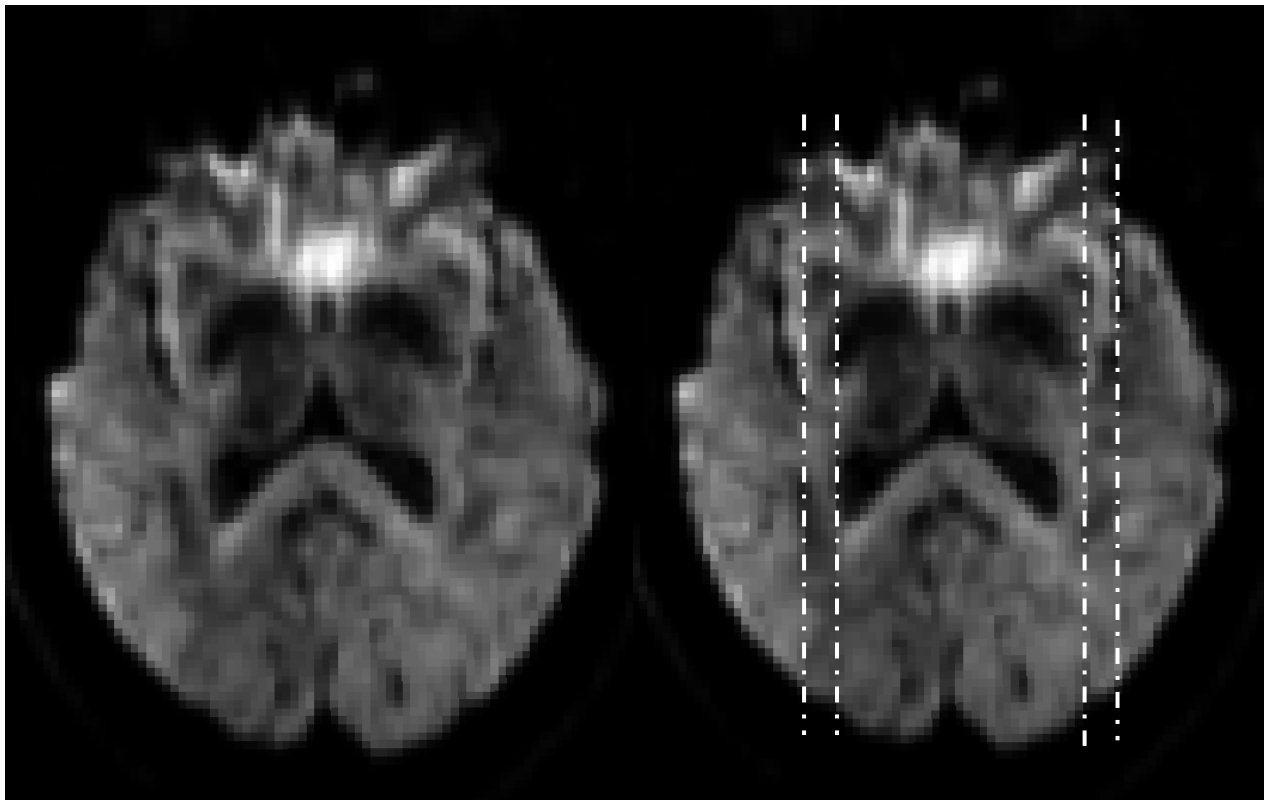

Figure 2.10 “Double-bar artifact” outlined on the right, there are other “bar artifacts” visible in this figure, seen in conjunction with distortion particularly in Zoltan protocol.

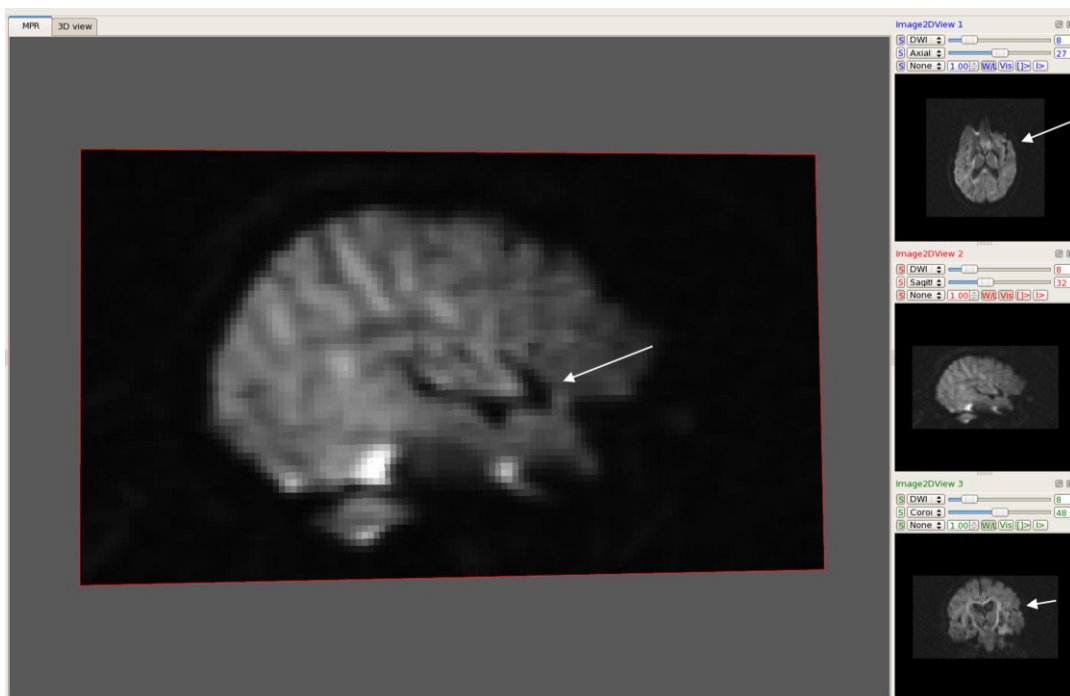

Figure2.11 Lateral sulcus anomaly present in all protocols, but more consistently in Zoltan dataset

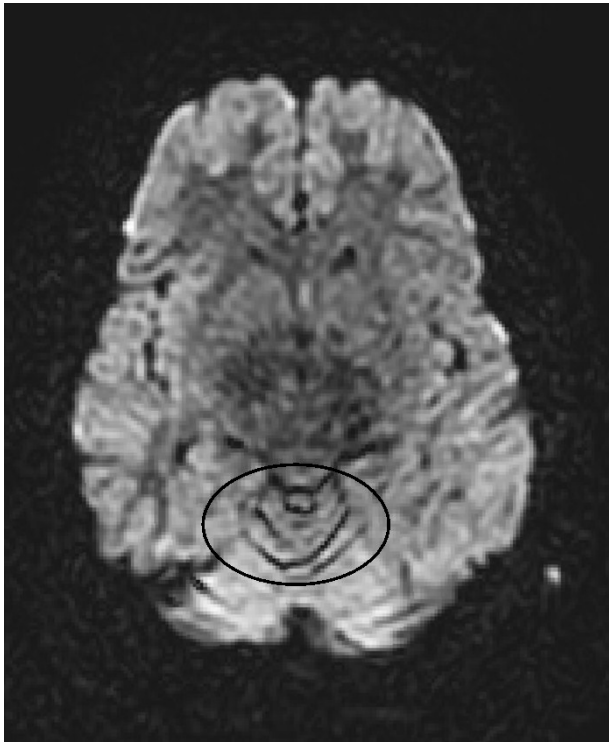

Figure 2.12 Cartoon/blur artifact in cerebellum
 This artifact was noted, but not excluded due to its specific location in the cerebellum and areas with high CSF (such as along ventricle borders)

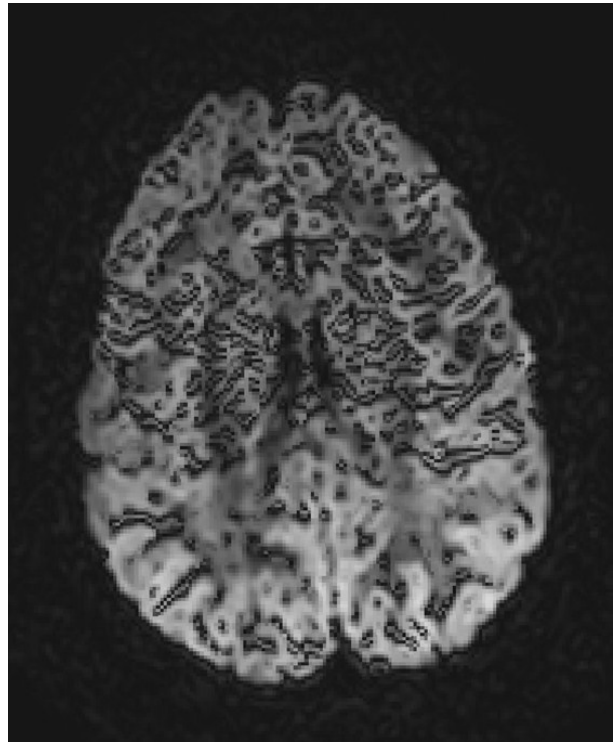

Figure 2.13 Extreme cartoon/blur
 This artifact was automatically excluded by the protocol in QC.

Note: Beware of “false artifacts” The issue below is due only to the positioning of the head and not a scanner or acquisition-related artifact

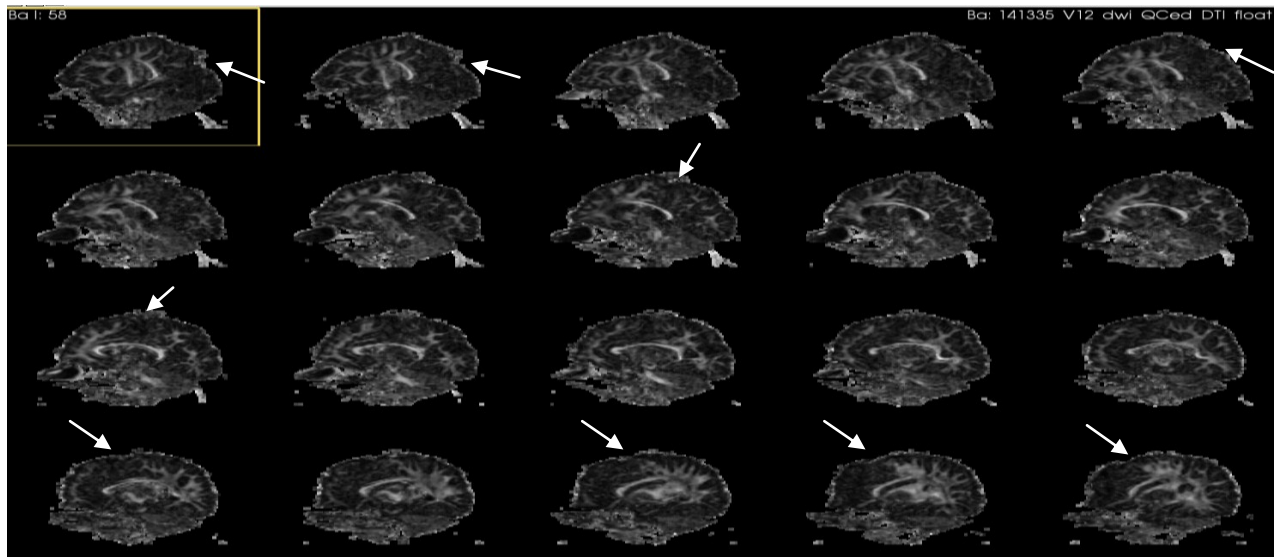

Figure 2.14 Falsely perceived anomaly or artifact - A superior indentation appears to “travel” in the anterior-posterior direction as the sagittal slices progress, shown with arrows. This can occur in cases where the axial direction is “yawed” or rotated in relation to the sagittal plane. (shown in next figure, 2.15).

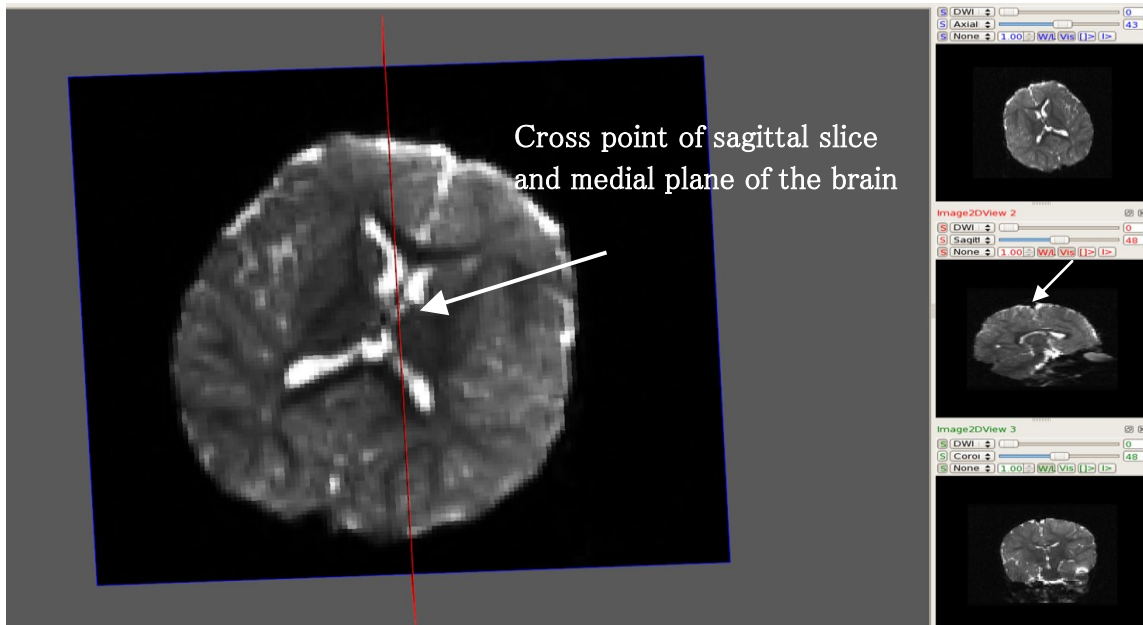

Figure 2.15 Rotated axial slices – As the sagittal plane crosses the medial plane of the brain at angle, the cross-point appears as an “indentation” in the sagittal view, seen above and in Figure 2.13.

B. Directional Spatial Distribution QC

- i. After making and saving manual exclusions, select the 3D view tab and click on the sphere. The sphere roughly represents the brain. To examine the coverage of automatic QC exclusions spatially, load the original `~.nrrd` file. Select the F and I icons to view distribution of directionality. The F represents the directions of the currently loaded file, in this case, the original `~.nrrd` file before QC. These directions are represented in blue. The I represents the directions left after automatic QC, labeled in green. Note any major unevenness in spatial distribution caused by “clustering” of excluded gradients. See Figure 2.16
- ii. DTIPrep1.1.6 does not currently have the capability to display an overlay of manual exclusion changes with the original DWI file’s directions. One can simply review the distribution of gradients after visual checking by loading the `~VC.nrrd` file and clicking on the F icon to see the file’s gradients displayed in blue.

[For the purposes of the TrackHD study, “major unevenness in spatial distribution” was defined generously. For example, no documentation/failures of subjects due to spatial gaps occurred unless a visual estimation equals approximately 40% or more of the sphere.]

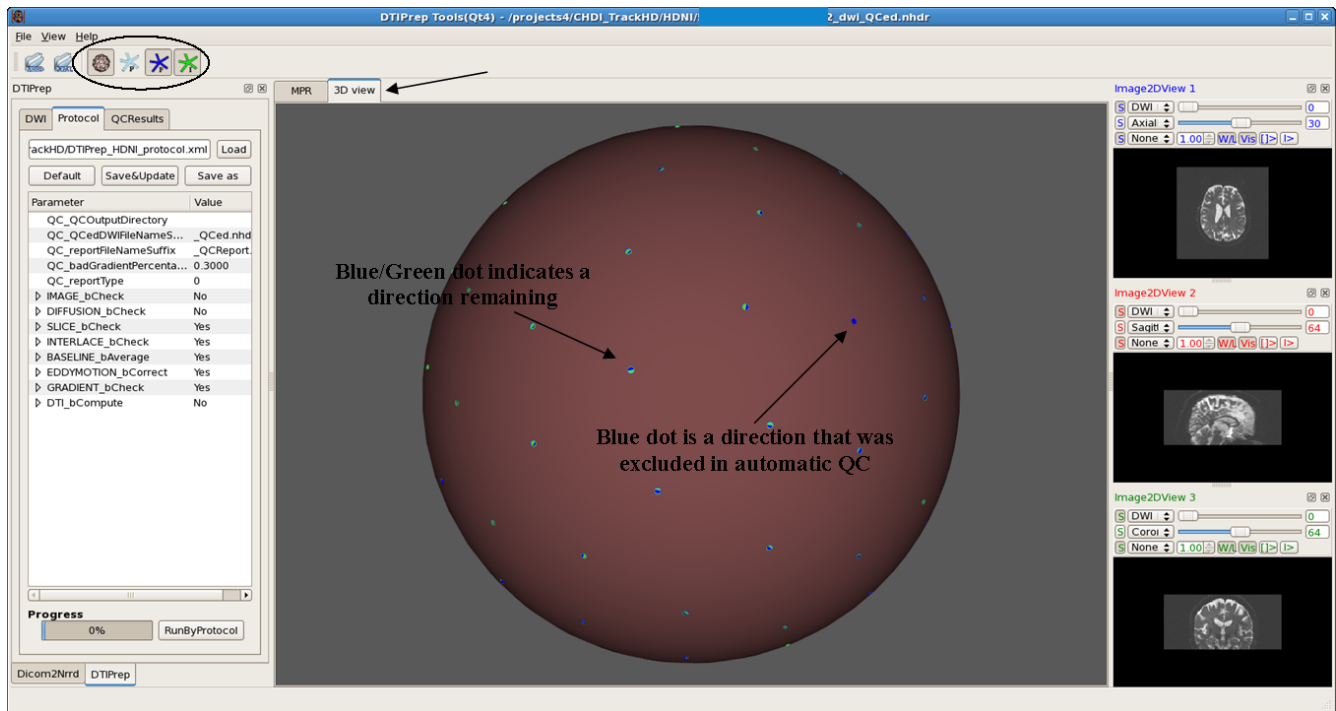

Figure 2.16 3D View displaying distribution of direction of gradients before and after automatic QC by DTIPrep

C. Preliminary DTI Tracking QC (glyphs and fiducial seeding)

- i. Convert `~dwi_VC.nrrd` (or `~QCed.nrrd` if there are no manual extractions) files into `~.nrrd` files using `CreatedDTIImages.script` (OR independently use `dtiestim` for DTI conversion, `dtiprocess` to create scalar diffusion and other files, and `unu convert` – available from Slicer- for float conversion)

Open `~float.nrrd` file in Slicer under `File>Add Volumes>Apply`

- ii. Glyph check

- a) Under the “Volumes” module, select the “Display” drop down menu and change the Scalar Mode to “Color Orientation”
- b) Select all three boxes in the “Glyphs Visibility Display” area
- c) Adjust spacing setting as necessary to clearly see the individual glyphs
- d) Look at the directionality of the glyphs in the Axial window, examine the Corpus Callosum, genu and splenium, to ensure that the glyphs are following the tract
- e) Do the same with the coronal section of the CC, which can be seen in the Coronal slices. After QC check, deselect the three glyph visibility boxes

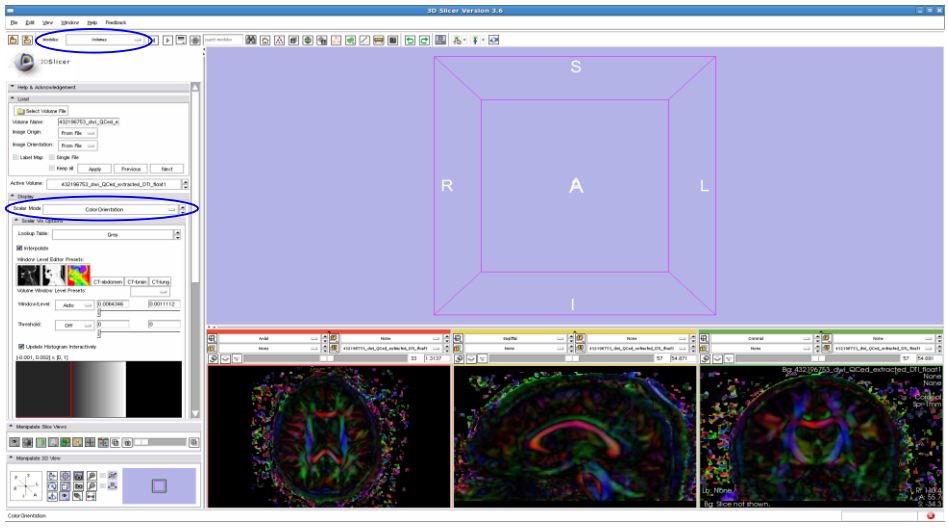

Figure 3.1
 Selecting
 “Color Orientation”
 in the Scalar Mode

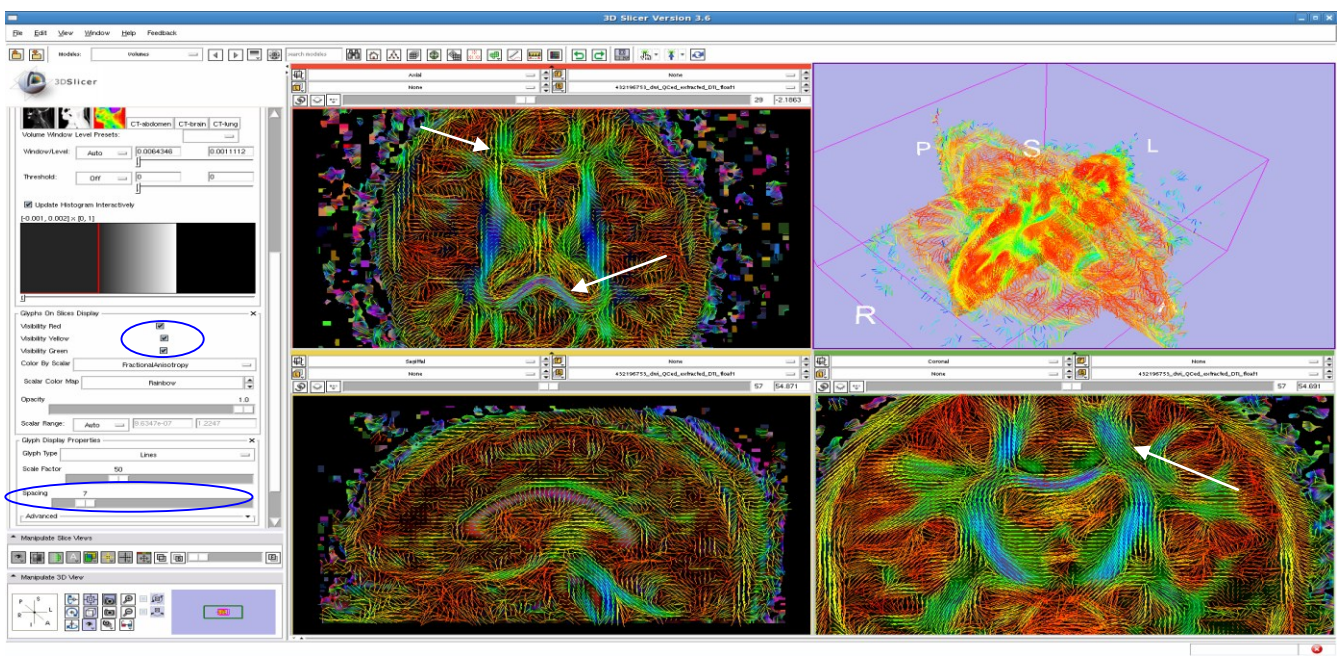

Figure 3.2 Viewing Glyph Directions in Slicer – Selecting “glyph visibility” and changing the spacing

iii. Tracking using Fiducial Seeding

- a) Select the “Fiducials” Module and click on the arrow icon in the top icon toolbar, selecting “Use mouse to create-and-place persistently” to place seeds for five tracts: Corpus Callosum (genu, splenium, coronal); Cingulum, Uncinate, Arcuate, and Internal Capsule
- b) Directionalities are demonstrated in the color map along the following orientations: red is left/right, green is anterior/posterior, and blue is inferior/superior

Figure 3.3 Incorrect Glyph Directions in Slicer – It is imperative to regulate this problem before continuing with QC, otherwise the resulting tracts are incorrect

c) Seedmap labeling of tracts

- CC – Starting in the Sagittal plane, identify the CC, which typically appears red in DTI Color Orientation maps. It is bounded superiorly by the cingulum and inferiorly by the lateral ventricles. Place a fiducial in the most anterior part to mark the genu. Place another label in the posterior section of the CC, to mark the splenium. In the coronal view, mark the CC at its vertex to track the coronal fiber bundles of the CC.
- Cingulum – In the Coronal view, superior to the CC, is the cingulum appearing normally as two green “teardrop” shaped bodies. Mark the left side cingulum.
- Uncinate – In the axial view, move inferiorly through the slices. Lateral to the brainstem, the anterior tip of the inferior longitudinal fasciculus appears blue/purple. Place a fiducial on the right side to mark the uncinate.
- Arcuate (2 fiducials) – In the axial view, locate the arcuate. Lateral to the inferior fronto-occipital fasciculus/inferior longitudinal fasciculus, and at the temporo-parietal junction towards the posterior direction of the brain, lies a blue/purple portion of the arcuate. Place a fiducial here. “The fronto-parietal portion of the arcuate fasciculus encompasses a group of fibers with antero-posterior direction (green)” that can be found lateral to the corticospinal tract a few axial slices superior from the last fiducial, place a second marker here. (Catani et. al., 2008, “A diffusion tensor imaging tractography atlas for virtual in vivo dissections”)

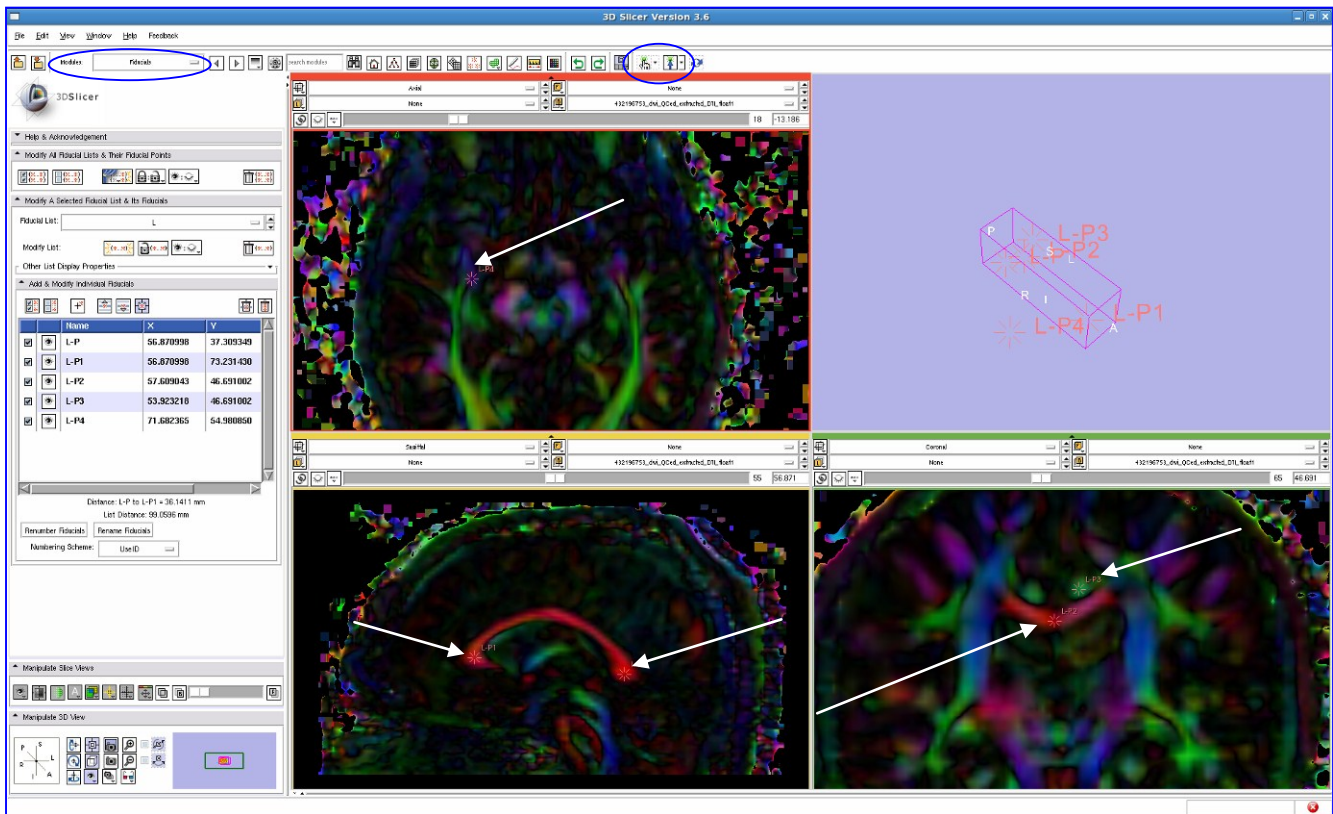

Figure 3.4 Placing Fiducial Label Seeds to track the Uncinate, Cingulum and Corpus Callosum (genu, splenium, and coronal section)



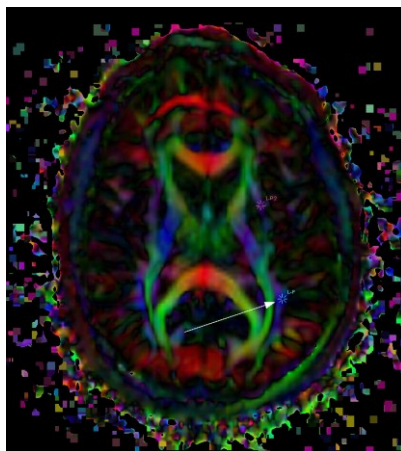

- Place one fiducial in posterior portion (normally blue/purple) of the arcuate. (see left)
- Place another several slices up in the superior direction next to corticospinal tract; the arcuate is usually green here. (see right)



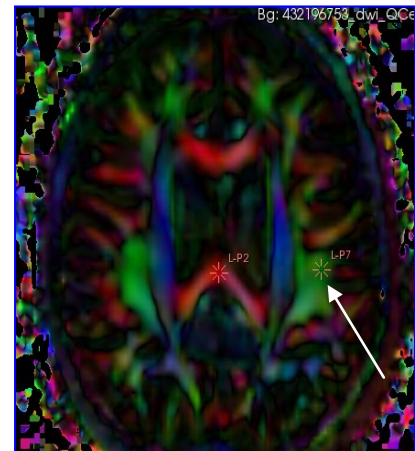

- Internal Capsule – In the coronal view, medial to the arcuate and inferior longitudinal fasciculus and lateral to the CC is the internal capsule. Usually, it is mostly blue/purple. Place 2-3 fiducials in the internal capsule, particularly, in the most inferior part of the IC that is blue/purple

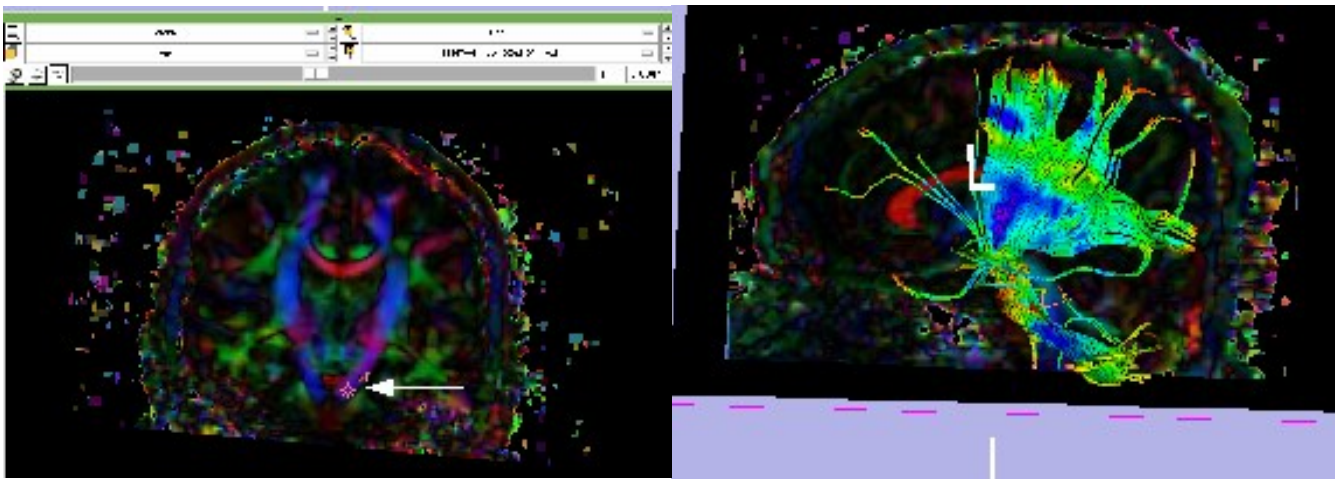

Figure 3.5 Placing Fiducial Label Seeds to track the Internal Capsule (IC) in Slicer

d) Diffusion Tractography for preliminary QC

- Under “Modules”, go to Diffusion > Tractography> Fiducial Seeding; Choose “L” from the “Select FiducialList or Model” drop down menu, then “Create New Fiber Bundle” from the “Output Fiber Bundle Node” drop down menu.
- Set the Stopping Value to 0.10, the Fiducial Seeding Region (mm) to 6.0 mm, and the Fiducial Seeding Step Size (mm) to 1.0 mm.

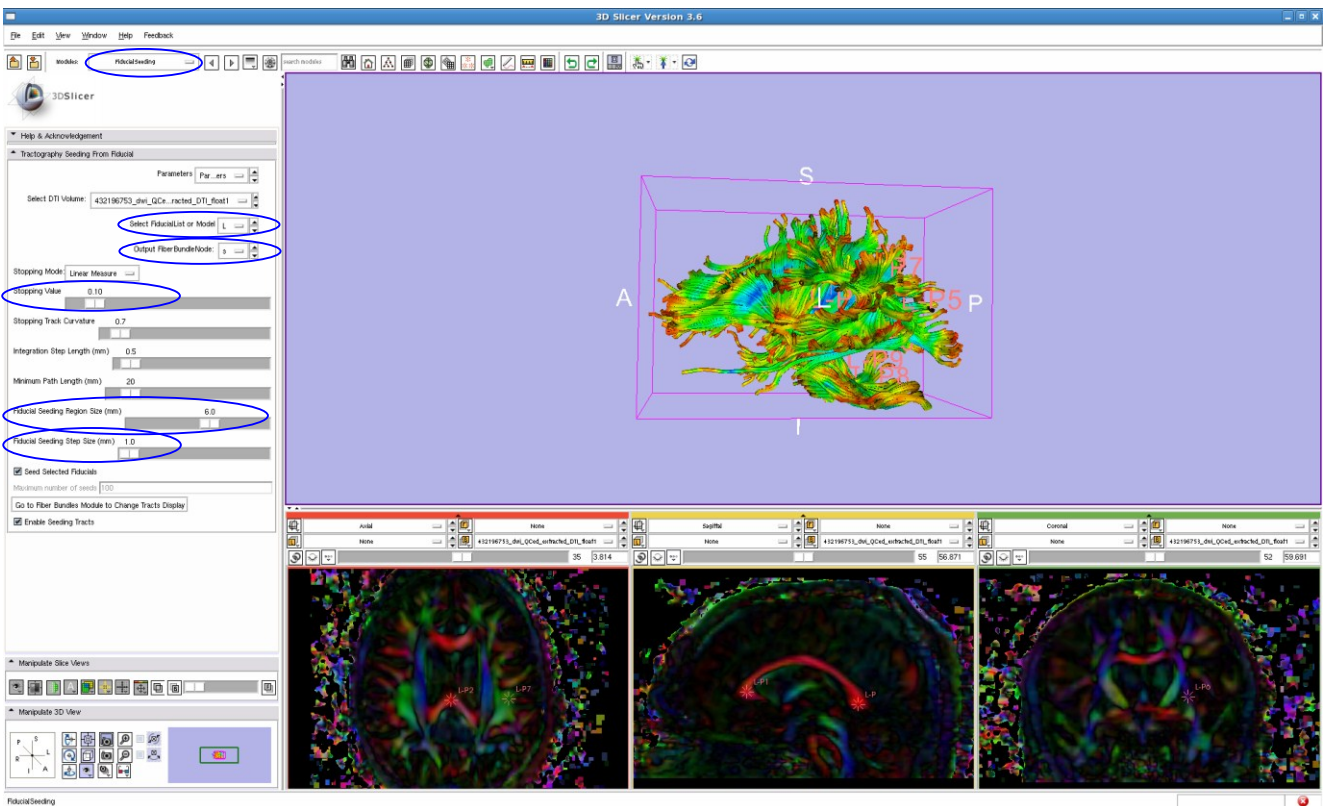

Figure 3.6 Diffusion Tractography of Fiducial Labels

- [Optional] To increase speed and performance, it is possible to change the display of tubes to lines. Go to Diffusion > Tractography > Fiber Bundles. Click on the “Lines” tab and select the “Visibility” box. Click on the “Tubes” tab and deselect the “Visibility” box.

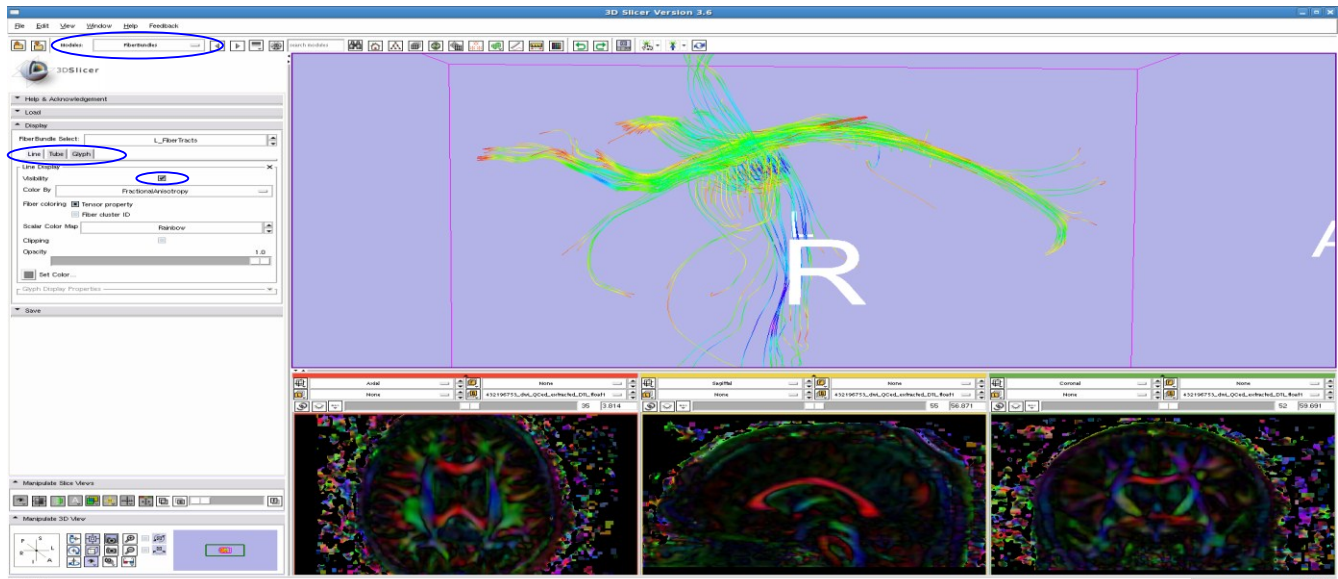

Figure 3.7 Cingulum fiber bundle tractography viewed with Line display

- Return to the Fiducials module; deselect any labels that are undesired to appear in the 3D Viewing pane. Look to ensure that all tracts are present. If they are incomplete, add more fiducial seeds in areas that are lacking. Or, move the existing labels using the “Use mouse to Pick-and-Manipulate persistently” option under the hand icon.

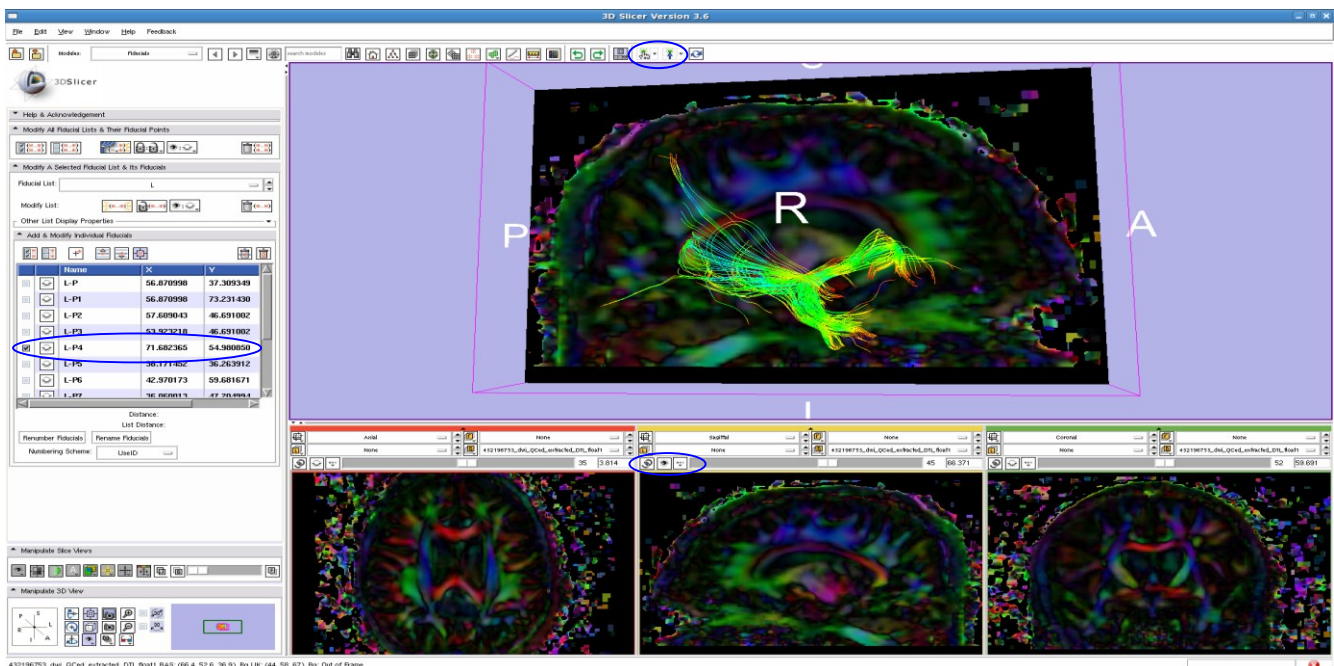

Figure 3.8 Uncinate label only selected, shown with Sagittal slice in 3D window

e) Record any unusual tracts; if correlated with unusual coloration of the ColorFA, see appendix- Color Artifact PowerPoint

If the above steps are not successful, note any incomplete or missing tracts.

Figure 3.9 (right) displays an unusual-looking genu and splenium. In this example, the pathology of the subject (observe enlarged lateral ventricles), rather than tractography, is the suspected cause of the difference and was appropriately documented in the visual QC notes.



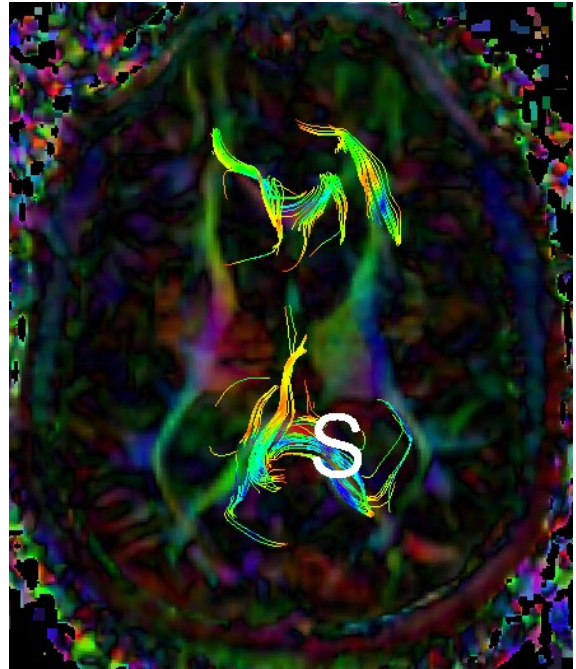

C. Visual QC for Signal Loss and Anomalies in the Scalar Diffusion Parameters

- i. CreatedTIImages.script created the last of the separate scalar diffusion parameter files
- ii. In ITK SNAP, open each scalar diffusion parameter ~.nrrd file – either reviewing them individually or using the “multisession cursor” option to scroll through the multiple images at once. Fractional Anisotropy – FA; Mean Diffusivity – MD; Axial Diffusivity – AD; Radial Diffusivity – RD

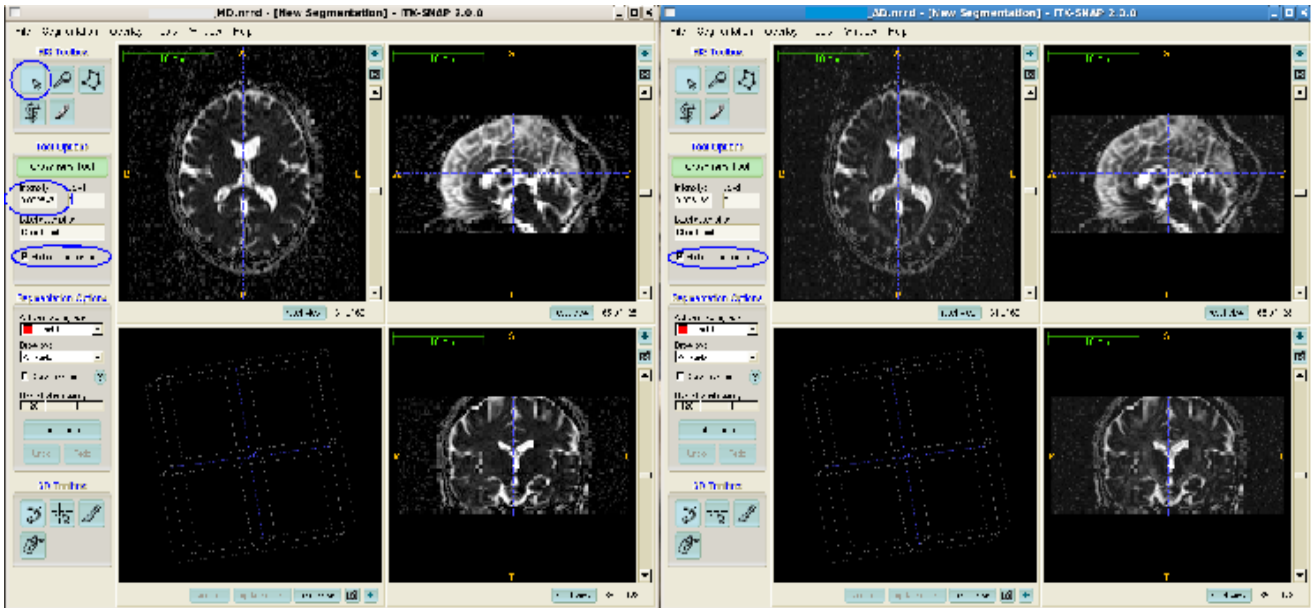

Figure 4.1 “Multisession Cursor and Crosshairs tool on AD and MD NRRD files”

- Adjust the contrast as necessary in Tools>Image Contrast, manipulate the graph to change the darkness and brightness of the images
- Visually check all slices for signal loss/noise represented by pixilated bright spots in the FA file and dark spots in the MD, AD, and RD files.



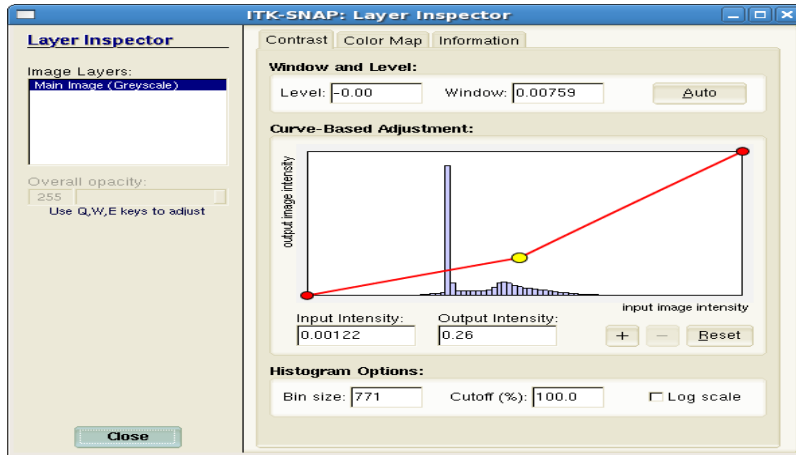

- Look for clusters of this perceived signal loss. If present, click the Crosshairs tool in the area and review the intensity information. In the FA, anatomy should not equal more than 1.0.

Figure 4.2 Adjusting Image Contrast in ITK SNAP

In the MD, RD, and AD files, it should not be less than zero. If these intensities are more than 1.0 and less than 0, note the area for signal loss.

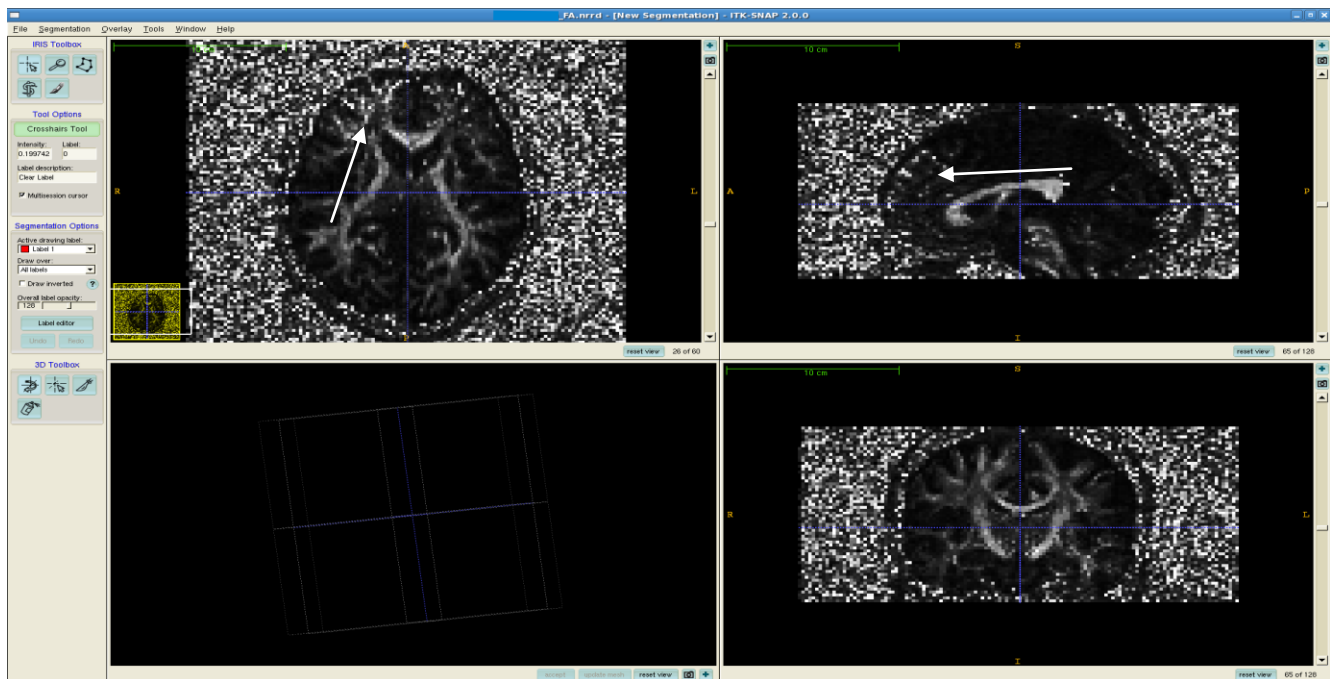

Figure 4.3 Signal Loss demonstrated in FA image in Right Pre-Frontal Lobe

- Observe that some signal loss in the orbital regions is typical

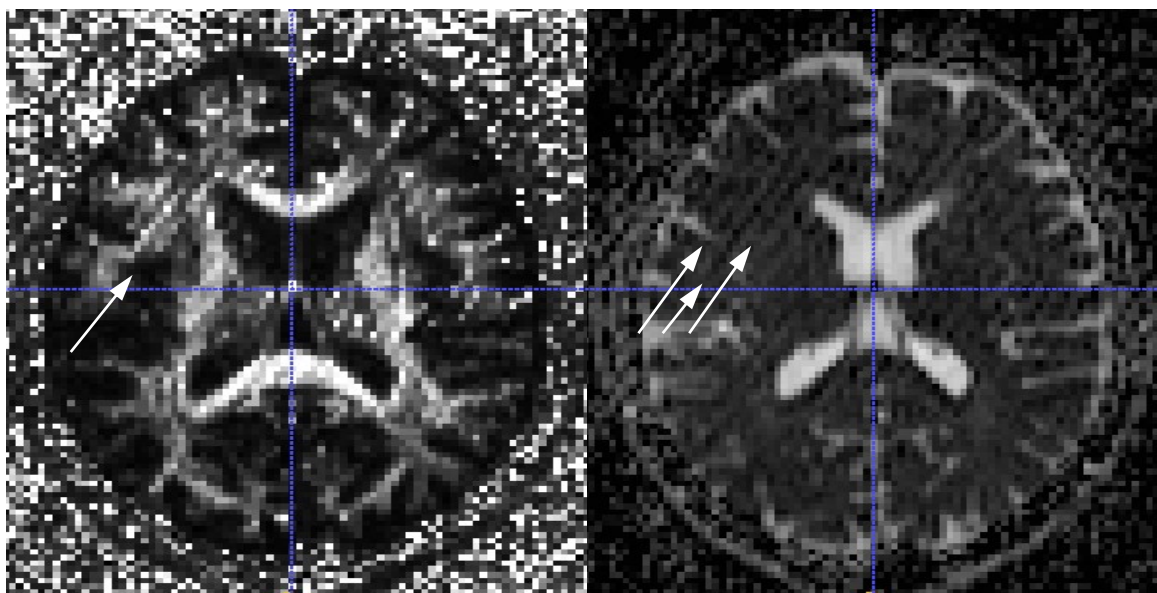

Figure 4.4 Diagonal NRRD artifact displayed in ITK SNAP, FA and MD images respectively
This case was subsequently failed as a result of this issue with image-acquisition

- c) During the visual check, also note any anomalous regions that may be due to anatomical lesions or problems in image acquisition. In this study, five types of artifacts were identified in the scalar diffusion files: diagonal NRRD artifact, possible motion artifacts, wrapping artifacts, a pre-frontal anomaly traced to the Philips protocol, and distortion-related signal loss artifacts.
- Diagonal NRRD artifact, Figure 4.4 demonstrates this diagonal striping artifact. The MD image reveals the large extent of the brain area affected by this issue.



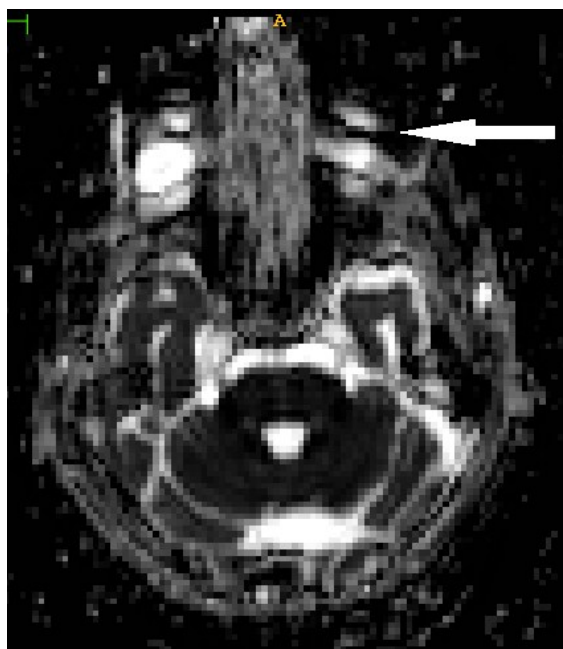

Figure 4.5
(left)
Possible
motion
artifacts in
the NRRD
files

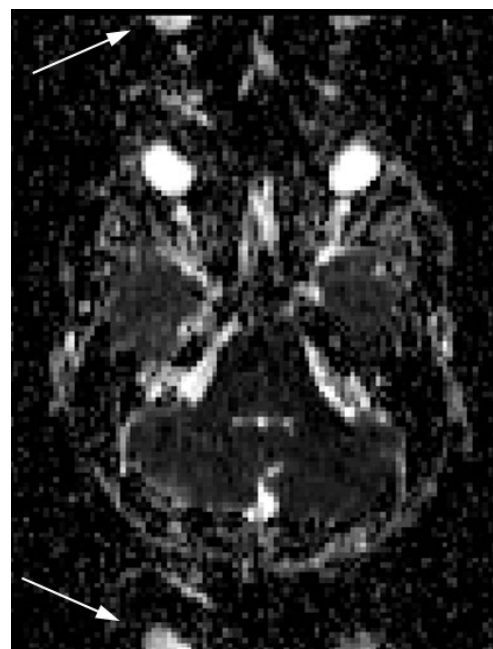

Figure 4.6
(right)
Wrapping
artifacts in
the NRRD
files

- Possible motion artifacts such as the one displayed in Figure 4.5 are often apparent in inferior axial slices up through the eye area. Like all visually detected artifacts, these are noted in visual QC notes.
- Wrapping artifacts contain one or several “shadow” images that may or may not be inverted. In Figure 4.6, the eyes clearly mark this artifact.

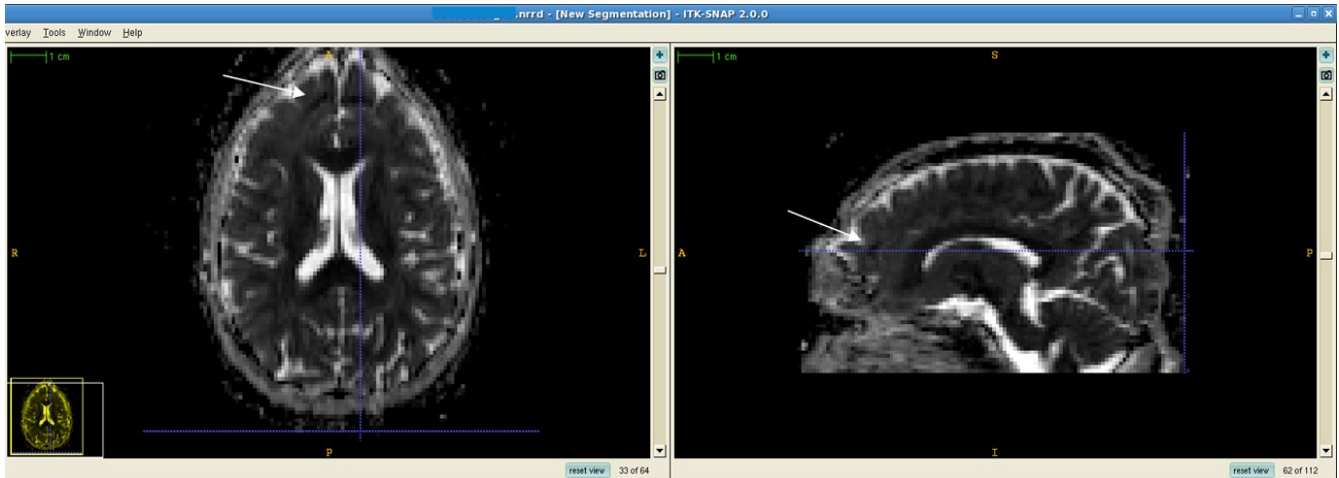

Figure 4.7 Pre-frontal anomaly in RD ~.nrrd file, axial and sagittal views

- Figure 4.7 demonstrates a pre-frontal anomaly in ~50% of a dataset from a Philips protocol. It is mostly visible in axial views, but is occasionally visible in the sagittal view as well.
- If available, the color FA can be loaded on top of the FA ~.nrrd file in ITK SNAP for closer examination of such anomalies. Go to File>Open RGB Image. Click “Browse” to find the appropriate color FA ~.nrrd file

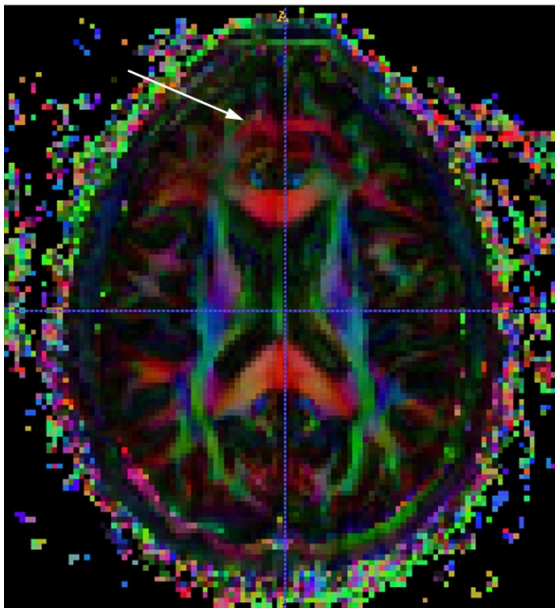

Figure 4.8 Pre-frontal anomaly in FA_color ~.nrrd file, Axial view in ITK SNAP

This is the same case and anomaly as in Figure 4.7, but viewed in the FA color file. The red arc showing in the pre-frontal area is not a result of anatomy and may be examined in Slicer for further evidence in determining whether the anomaly is anatomical or acquisition-based.

- Figure 4.9 displays evidence of both wrapping artifacts and pre-frontal distortion-related signal loss. A similar type of artifact is shown in the posterior part of the occipital lobe in Figure 4.10

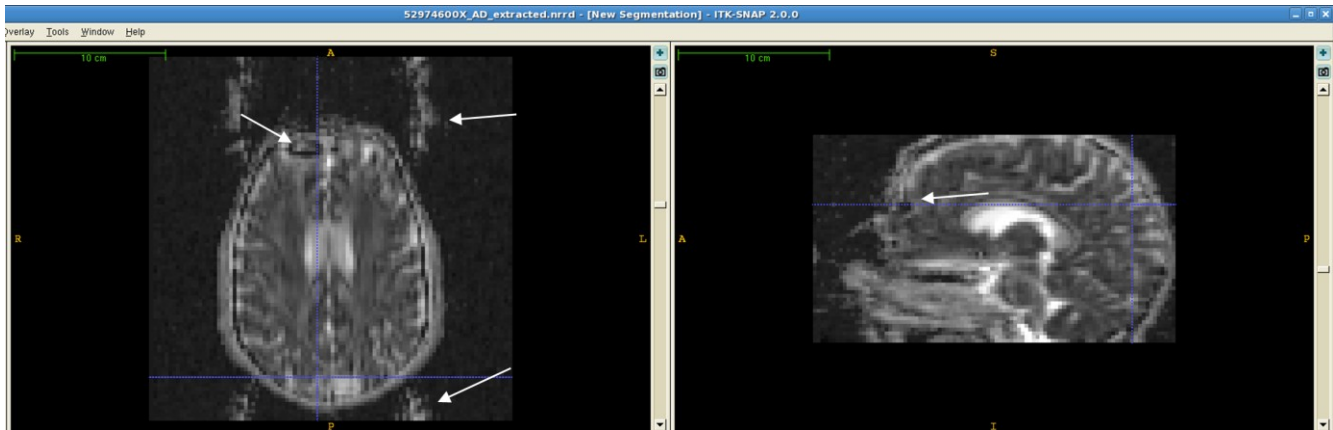

Figure 4.9 Wrapping artifacts, anterior pre-frontal signal loss, and frontal distortion shown in AD

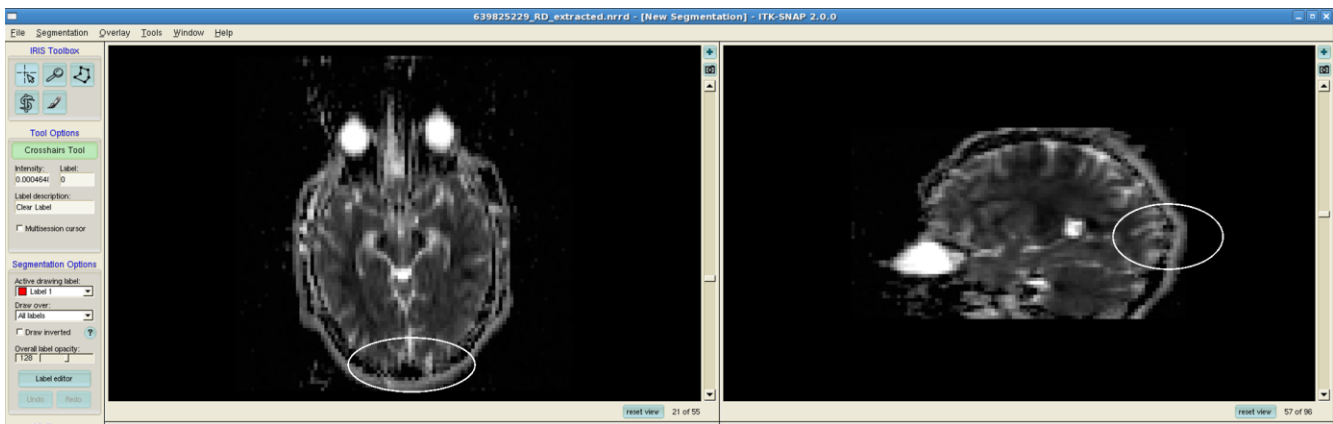

Figure 4.10 Posterior occipital signal loss

D. Reporting

- i. The automatic QC report is ~QCReport.txt created by the DTIPrep QC protocol.
- ii. After selecting the appropriate Quality Control Result (pass, fail, or borderline), record all QC notes including coverage issues, percentage of gradients automatically excluded by DTIPrep, gradient numbers of manual exclusions, and Visual QC notes in the QC note field for each subject (example in the Appendix, Table 2)

APPENDIX

Table 1

Basic commands and functions of DTIPrep GUI	
3D Window Zoom	Place cursor outside of visible planes in 3D window - hold right-click on the mouse OR scroll ball, up = zoom in (+); down= zoom out (-);
Contrast	In 3D window or 2D windows - left click on image. This function is omnidirectional, but general guidelines are: down - brighter, up - darker, left - more contrast, right - less contrast
Scrolling through gradients	Use top scroll bar labeled “DWI” on any of the 2D windows (Image2dViewers)
Scrolling through slices	Use the second scroll bar labeled by the name of the desired plane (i.e. axial, sagittal, coronal) in the appropriate 2D window
Plane visibility in 3D window	Click on the “Vis” button in the appropriate 2D window to selectively view certain planes (axial, sagittal, coronal) in the 3D viewing area
Window level contrast 2D Images	Click on the “W/L” button to the left of the “Vis” button to synchronize contrast in the 2D windows with contrast controls in the 3D window

Table 2

Sample Notes Page						
Subject ID	Status	Downloaded	Conversion to NHDR	DTIPrep pass	Visual QC pass	Upload of dataset
#####	Borderline, coverage (intermediate)	02/24/15	02/25/15	03/03/2015, Bad coverage, cerebellum major cut; 6 (18%) directions excluded, 1 direction (# 4) manually extracted	03/03/2015, pre-frontal artifact in NRRD files	04/01/15
#####	Pass	09/15/15	09/16/15	09/20/15; no auto excl; 1 grad # 15 manually excluded (slight low intensity in ax @ 42, 54); intense areas - border temporal lobe, inf. PF lobe;	09/21/11; some noise showing in Slicer FA genu; - Color FA very noisy; all tracts are normal	04/01/16

1. RicianLMMSE – <http://www.slicer.org/slicerWiki/index.php/Modules:RicianLMMSEImageFilter-Documentation-3.6>

2. JointRicianLMMSE - <http://www.slicer.org/slicerWiki/index.php/Modules:JointRicianLMMSEImageFilter-Documentation-3.6>

Color Artifact PowerPoint

http://www.nitrc.org/docman/view.php/283/1067/ABC_artifact_demo_anonymized_ppt.ppt